

Management of Complications After Lung Resection

Prolonged Air Leak and Bronchopleural Fistula



James M. Clark, MD, David T. Cooke, MD, Lisa M. Brown, MD, MAS*

KEYWORDS

• Bronchopleural fistula • Air leak • Thoracic surgery • Perioperative management

KEY POINTS

- Prolonged air leak or bronchoalveolar fistula is common and can usually be managed with continued pleural drainage until resolution.
- Bronchopleural fistula is rare but is associated with high mortality, often caused by development of concomitant empyema.
- Bronchopleural fistula should be confirmed with bronchoscopy and often can be treated endoscopically, but may require operative stump revision or window thoracostomy.

PROLONGED AIR LEAK

Background

The most common postoperative complication after elective lung resection is an alveolar-pleural fistula, or air leak.¹ An air leak is defined as a communication between the alveoli of the pulmonary parenchyma distal to a segmental bronchus with the pleural space.^{2,3} Prolonged air leak (PAL) is defined by the Society of Thoracic Surgeons (STS) General Thoracic Surgery Database (GTSD) as an air leak persisting longer than 5 days postoperatively. The incidence of air leak after lung resection is 25% to 50% on postoperative day 1 and up to 20% on day 2.^{4,5} Although most air leaks resolve spontaneously with chest tube drainage, the incidence of PAL after lung cancer resection was 10% over the past decade within the STS GTSD,⁶ and 15% to 25% in other reports.^{7,8}

PAL negatively affects other perioperative outcomes. Patients with PAL have significantly increased length of stay, leading to increased cost. Among nonpneumonectomy lung resection

patients, those with PAL, compared with those without, had a mean length of stay of 7.2 versus 4.8 days ($P < .001$) and a 30% increase in the inpatient costs (\$26,070 vs \$19,558; $P < .001$).⁹ Similar results were shown in a cohort of video-assisted thoracoscopic surgery (VATS) lung cancer resection patients, with mean length of stay nearly twice as long compared with those without a PAL (11.7 vs 6.5 days; $P < .001$).¹⁰ These results are corroborated in the National Emphysema Treatment Trial data (11.8 vs 7.6 days; $P < .001$).¹¹ Medicare patients with PAL for 7 to 10 days after lung resection and greater than 10 days after lung resection had 30% and 100%, respectively, greater inpatient hospital costs compared with those with PAL less than 7 days ($P < .001$).¹² Postoperative intensive care unit readmission rates may be higher with PAL (9% vs 5%; $P = .05$),¹³ likely caused by associated complications such as pneumonia and empyema.^{11,14} The incidence of empyema is 10.4% with PAL greater than 7 days, compared with 1% with air leaks less than or equal to

Section of General Thoracic Surgery, Department of Surgery, University of California, Davis Health, 2335 Stockton Boulevard, 6th Floor North Addition Office Building, Sacramento, CA 95817, USA

* Corresponding author.

E-mail address: imbrown@ucdavis.edu

Twitter: [@JamesClarkMD](https://twitter.com/JamesClarkMD) (J.M.C.); [@DavidCookeMD](https://twitter.com/DavidCookeMD) (D.T.C.); [@LisaBrownMD](https://twitter.com/LisaBrownMD) (L.M.B.)

Thorac Surg Clin 30 (2020) 347–358

<https://doi.org/10.1016/j.thorsurg.2020.04.008>

1547-4127/20/© 2020 Elsevier Inc. All rights reserved.

7 days ($P = .01$).¹⁵ PAL requires prolonged chest tube drainage, which increases postoperative pain,^{1,16} respiratory splinting leading to increased pneumonia risk,¹¹ venous thromboembolic risk caused by diminished mobility,¹⁶ and necessity for additional procedures such as chemical or mechanical pleurodesis.¹⁷ In addition, the PAL rate was twice as high among readmitted lobectomy patients compared with those who did not require readmission (21.4% vs 10.2%; $P < .001$),¹⁸ PAL also is associated with increased in-hospital mortality.¹³ Patients with an air leak have a 3.4 times greater risk of death than those without (95% confidence interval [CI], 1.9–6.2).⁹

PREOPERATIVE RISK FACTORS

Demographic Factors

Patients undergoing lung resection who develop PAL are often older than those who do not,¹⁹ with many PAL predictive tools using an age cutoff of greater than 65 years.²⁰ Men are 11% to 39% more likely than women to have a PAL.^{6,9}

Clinical Factors

Patients with a lower body mass index are at increased risk of PAL, with cutoff less than or equal to 25 kg/m² commonly studied.^{6,20} Emphysematous disease processes such as chronic obstructive pulmonary disease dramatically increase the odds of PAL.⁹ Resection through emphysematous bullous tissue can make adequate sealing of parenchymal transection lines with staplers more challenging. Decreased forced expiratory volume in 1 second (FEV₁) is a strong independent predictor for PAL.^{6,11,20,21} Lower diffusion capacity of the lung for carbon monoxide (DLCO) also increases the risk of PAL.^{11,20} Several case series of patients with pulmonary disease associated with infectious agents such as tuberculosis and aspergillosis have shown a high risk of PAL.^{22–24}

INTRAOPERATIVE RISK FACTORS

Larger parenchymal resections tend to increase the risk of PAL. Fissure dissection during lobectomy and bilobectomy, particularly in the setting of an incomplete fissure, can cause parenchymal tears leading to air leaks.^{1,25} Using a fissureless dissection technique significantly reduces the risk of PAL (odds ratio [OR], 0.32; 95% CI, 0.22–0.51).²⁵ In addition, longer staple lines required for lobectomies rather than sublobar resections increase the length over which a staple line air leak can potentially occur. As such, lobectomy has been shown to have 1.5 to 2.0 times increased odds of PAL compared with segmentectomy or

wedge resection.^{9,13} When comparing types of lobar resections, resection of upper lobes regardless of laterality has been shown to increase the odds of PAL.¹³ Concordantly, review of the Cleveland Clinic experience in lobectomies found that resection of the left lower lobe was an independent predictor for protection against PAL.²⁶

Presence of pleural adhesions, which can be highly vascular and require extensive adhesiolysis, is a substantial risk factor for PAL.¹¹ Pleural adhesions were the only independent risk factor for PAL in a recent cohort of 1051 lung cancer resection patients (OR, 2.38; 95% CI, 1.43–3.95)¹⁰ and are an important intraoperative risk factor in several PAL prediction scores.^{20,27,28}

POSTOPERATIVE RISK FACTORS

Postoperative mechanical ventilation is the only postoperative risk factor identified for development of PAL,²⁹ with up to a 19% incidence of air leak in pneumonectomy patients requiring postoperative ventilation.³⁰

PROLONGED AIR LEAK PREDICTIVE SCORES

Numerous investigators have proposed scoring systems to predict the risk of PAL.^{6,20,27,28,31–36} Brunelli and colleagues³² proposed a PAL risk score in 2004 including FEV₁, pleural adhesions, and upper lobe resections.²⁰ Their group revised and validated their score in 2010, based on 4 factors: age greater than 65 years (1 point), pleural adhesions (1 point), FEV₁ less than 80% (1.5 points), and body mass index (BMI) less than 25.5 kg/m² (2 points) (Table 1). PAL risk increased stepwise with each class: class A (0 points), 1.4%; class B (1 point), 5.0%; class C (1.5–3 points), 12.5%; class D (>3 points), 29.0%. Lee and colleagues²⁷ devised a PAL prediction tool based on the Canadian experience that similarly included pleural adhesions, FEV₁, and DLCO, and a more complex index of PAL model was produced by French investigators including male sex, BMI, dyspnea score, pleural

Table 1
Aggregate prolonged air leak risk score derived by Brunelli and colleagues³²

	Points
Age >65 y	1
Presence of pleural adhesions	1
Forced expiratory volume in 1 s <80%	1.5
BMI <25.5 kg/m ²	2

From Brunelli A, Varela G, Refai M, et al. A scoring system to predict the risk of prolonged air leak after lobectomy. *Ann Thorac Surg*. 2010;90(1):206; with permission.

adhesions, lobectomy or segmentectomy, bilobectomy, bullae resection, pulmonary volume reduction, and upper lobe resection.^{28,34} Brunelli and colleagues³³ have updated their own European Society of Thoracic Surgeons risk score, finding that male gender, FEV₁ less than 80%, and BMI less than or equal to 18.5 kg/m² better predict PAL in VATS patients.

An STS GTSD study of 52,198 patients formulated a PAL score dichotomizing patients as either high or low risk. The score includes all variables easily determined preoperatively: BMI less than or equal to 25 kg/m² (7 points), lobectomy or bilobectomy (6 points), FEV₁ less than or equal to 70% (5 points), male sex (4 points), and right upper lobe (3 points) (Table 2). A score greater than 17 points predicted a high PAL risk compared with less than or equal to 17 points as a low PAL risk (19.6 vs 9% incidence, respectively), with a sensitivity of 30%, specificity of 85%, negative predictive value of 91%, and positive predictive value of 19%.

AIR LEAK EVALUATION

An air leak is identified by observing air bubbling into the water seal chamber of the pleural drainage canister. Such a finding warns that removal of a chest tube is likely to result in continued parenchymal air leak with subsequent pneumothorax development. Recently, digital drainage systems have been developed to better objectively evaluate air leaks.³⁷ Such drainage systems can provide real-time monitoring of continuous air flow and pleural pressure as well as accurate drainage volume measurements.³⁸ A recent Japanese study found that persistent air flow greater than or equal to 20 mL/min at 36 hours postoperatively was highly predictive of PAL, with sensitivity and specificity of 91% and 73%, respectively, and receiver operating characteristic c-statistic of 0.88 (95% CI, 0.80–0.96).³⁹ A Canadian group used modeling of

digital drainage system data to accurately predict air leak recurrence after chest tube removal with sensitivity of 80% and specificity of 88%.⁴⁰ Other studies have found no difference in chest tube duration or length of stay with the use of digital drainage systems.⁵ Although widespread implementation of digital pleural drainage systems to improve chest tube removal decision making has been slow to gain traction, this may change in the future as health systems attempt to identify ways to reduce prolonged lengths of stay.

PRINCIPLES OF MANAGEMENT

Most uncomplicated alveolar-pleural fistulae resolve with chest tube drainage and expectant management.⁴¹ Although chest tube management strategies vary, many surgeons advocate keeping chest tubes on –20 cm of water suction until the morning of postoperative day 1, at which time tubes are transitioned to water seal.^{4,42,43} A small air leak at this time may be best managed on water seal, but a new or enlarging pneumothorax or development of subcutaneous emphysema should prompt return to suction.⁴⁴ A meta-analysis of 7 randomized trials found no differences in the incidence of PAL, chest tube duration, or hospital stay when comparing initial postoperative chest tube management on suction versus water seal.⁴⁵

With the advent of portable pleural drainage systems, outpatient management of PAL is feasible and common, given that most resolve with adequate visceral and parietal pleural apposition.⁴⁶ Thus, patients can be safely discharged with chest tube in place for outpatient leak testing and removal.^{47,48} Such strategies may in part contribute to increasing postoperative day 1 discharges after anatomic lung resections, without increased risk of mortality or readmission.^{49–51} Four percent of STS GTSD contributing centers discharge more than 20% of anatomic lung resection patients on postoperative day 1.⁵⁰ However, this must be balanced with recent data indicating a 25% readmission rate and nearly 17% incidence of empyema in patients discharged with a chest tube after pulmonary resection, with more than 12% requiring decortication.⁵²

More aggressive management strategies have been explored for PAL, such as chemical pleurodesis (with tetracycline, talc, iodine, or silver nitrate),^{17,53} blood patch administration,⁵⁴ and endobronchial 1-way valve placement,^{55–58} which have shown some efficacy. None of these techniques have been compared in a randomized fashion, but case series have shown PAL resolution rates of greater than 95% with chemical pleurodesis, greater than 92% with autologous blood

Table 2
Prolonged air leak score derived by Seder and colleagues⁶

	Points
BMI \leq 25 kg/m ²	7
Lobectomy or bilobectomy	6
Forced expiratory volume in 1 s \leq 70%	5
Male sex	4
Right upper lobe procedure	3

From Seder CW, Basu S, Ramsay T, et al. A prolonged air leak score for lung cancer resection: an analysis of the STS GTSD. *Ann Thorac Surg.* 2019;108(5):1480; with permission.

patches, and greater than 93% with endobronchial valve (EBV) placement.¹⁷

BRONCHOPLEURAL FISTULA

Background

In contrast with alveolar-pleural fistulae, a bronchopleural fistula (BPF) is defined as a communication between a main stem, lobar, or sublobar bronchus with the pleural space.⁵⁹ The incidence of BPF is less than or equal to 1% for lobectomy and sublobar resections and 4% to 20% after pneumonectomy.^{60–62}

Historically, the mortality associated with BPF ranged from 20% to 50%.^{60,63–67} Modern series show a mortality of 11% to 18% for early BPF (within 30 days of surgery)^{62,68,69} and 0% to 7% for late BPF (beyond 30 days of surgery).^{68–70} BPF mortality risk is particularly high after pneumonectomy because there is often concomitant empyema caused by failure to control the bronchial stump leak, resulting in pneumonia of the remaining contralateral lung. Empyema after lobectomy likely occurs as a combination of PAL, percutaneous drain as a potential infectious nidus, and persistent pleural space.⁷¹ In contrast, more than 75% of postpneumonectomy empyemas occur in the setting of a bronchial stump BPF.^{62,72,73} The cause of BPF-induced empyema is direct pleural space contamination by mucocutaneous, respiratory, or digestive tract microbes. BPF-associated empyema carries a significant risk of cardiopulmonary complications, in excess of 61.5% versus 11.4% in patients without BPF ($P < .001$), and a mortality risk of 30.8% versus 3.9% in patients without BPF ($P < .001$).²⁹ BPF in conjunction with postpneumonectomy empyema has repeatedly been shown to be an independent predictor of mortality,^{67,74} especially early in the postoperative course when mortality ranges from 11.6% to 18% compared with late BPF from 0% to 7.1%.^{68,69} More recent data from France reported early (within 2 weeks of surgery) BPF-associated empyema mortalities of 19% compared with 5% when empyema occurs later (after postoperative day 14).⁶³ Survival differences become even more pronounced over time, with 1-year survival of 80% versus 47% for late versus early postpneumonectomy empyema ($P = .01$).⁶³ As such, this complication, which is primarily seen in pneumonectomy patients, must be recognized and addressed early to prevent significant morbidity and mortality.

PREOPERATIVE RISK FACTORS

Demographic Factors

Similar to alveolar-pleura fistulae, advanced age increases the risk of BPF. Age cutoffs of greater than

60 years and greater than 70 years have been shown to dramatically increase the risk of BPF development, with ORs of 1.18 (95% CI, 1.12–1.62) to 2.14 (95% CI, 1.14–3.93), respectively.^{68,69} A recent French BPF prediction model found that men had a 2.63 times greater odds of postpneumonectomy BPF than women ($P < .001$).⁷⁵

Clinical Factors

Diabetic microangiopathy causes small vessel ischemia throughout the end organs of the body, and the bronchial stump circulation is particularly prone to poor wound healing secondary to ischemia.^{71,76} A recent meta-analysis found that diabetic patients undergoing pulmonary resection had pooled increased odds of BPF of 1.97 (95% CI, 1.39–2.80) compared with nondiabetic patients,⁷⁷ which is corroborated in other BPF risk models.⁶⁸ Preoperative albumin level less than 3.5 g/dL is an independent predictor of BPF after pneumonectomy ($P = .02$), suggesting that poor wound healing of the bronchial stump leads to BPF development.⁷⁸ In addition, low BMI has been shown to increase BPF risk, with each additional 1-kg/m² decrease in BMI increasing the odds of BPF by 1.7 times ($P < .001$).⁷⁵

Benign Lung Disease

In general, the risk of BPF after pneumonectomy is higher for benign pulmonary disease, primarily infectious, rather than for cancer resections. Most case series analyzing BPF describe patients undergoing completion pneumonectomy (during which the risk of operative complications is invariably higher), because primary pneumonectomy for benign disease is rare.^{79–84} Analysis of the STS GTSD pneumonectomy experience shows 2.8 times greater odds of major complication, including empyema and BPF, for patients with benign disease versus lung cancer (95% CI, 1.35–5.82).⁸⁵ The French experience found that, of 5975 pneumonectomies over a decade, only 3.4% and 2.0% underwent pneumonectomy and completion pneumonectomy, respectively, for benign conditions.⁸⁶ However, these patients had a significantly higher complication rate (53% vs 39%) and in-hospital mortality (22% vs 5%) compared with those undergoing pneumonectomy for malignancy ($P < .001$). Other factors contribute to this increased risk of BPF and mortality in pneumonectomy patients with benign pathology. Thirty-seven percent of the pneumonectomies for benign disease were done in a nonelective fashion (compared with only 1.6% for malignant disease), which is a known risk factor for operative complications. In addition, pulmonary decortications and resections for

infectious disease are fraught with complication risk caused by dense adhesions and an infected operative field.^{71,87} Highly vascularized adhesions can cause significant bleeding and also increase the risk of bronchial ischemia intraoperatively. In addition, the proinflammatory state of acute infections such as pneumonia has been shown to increase the risk of BPF.^{69,88}

Neoadjuvant Therapy

For patients with malignancy, there are mixed results on the risk of BPF associated with induction chemotherapy. One purported effect is the risk of poor wound healing associated with chemotherapy.⁸⁰ One study from MD Anderson reported zero incidence of BPF or empyema in lobectomy and pneumonectomy patients who received neoadjuvant chemotherapy.⁸⁹ This finding was corroborated by more recent data from Pittsburgh, where investigators found similar BPF and empyema rates between patients receiving neoadjuvant chemotherapy versus upfront pneumonectomy (8.8% vs 7.3%; $P = .61$). Analysis by Hu and colleagues⁶⁸ of 684 patients undergoing pneumonectomy found neoadjuvant therapy to be an independent predictor of BPF (hazard ratio, 2.48; 95% CI, 0.05–0.28).

To this end, a recent meta-analysis of 30 studies of 14,912 lung cancer resection patients found that neoadjuvant chemotherapy alone did not increase the risk of BPF (OR, 1.86; 95% CI, 0.88–3.91).⁹⁰ Neoadjuvant radiotherapy alone (OR, 3.91; 95% CI, 1.40–10.94) or as combination chemoradiotherapy (OR, 2.53; 95% CI, 1.35–4.74) significantly increased the risk of BPF. Similarly, neoadjuvant radiotherapy was an independent predictor of late (but not early) BPF in the Shanghai experience (OR, 2.83; 95% CI, 3.12–30.96).⁶⁸ Radiotherapy induces bronchial mucosa ischemia,⁹¹ but the mucosal blood flow can recover in as little as 8 to 10 days after completion of therapy.⁹² Early radiation can cause mucosal edema and inhibit capillary angiogenesis, but late effects can cause fibrotic small vessel disease through radiation vasculopathy.⁹¹ In addition, radiation-induced mucosal ischemia may be exacerbated by the ischemia from bronchial vessel disruption associated with lymphadenectomy during lung cancer resection.⁷¹

POSTOPERATIVE RISK FACTORS

Immediate or early extubation should be the goal because prolonged positive pressure ventilation is an independent risk factor for early BPF.²⁹ The incidence of BPF can be as high as 19% in patients requiring mechanical ventilation postoperatively.^{30,61}

DIAGNOSIS

The signs and symptoms of BPF after lung resection can be varied and nonspecific, therefore it is important to have a high index of suspicion. Signs of empyema (leukocytosis, fever, pleural fluid on imaging, and purulence fluid on thoracentesis) should raise the concern for an underlying BPF. Continued air leak is common after lung resection, but a large continuous air leak should immediately raise the suspicion for air leaking from a bronchial rather than a parenchymal source. Development of a pneumothorax after chest tube removal could represent a continued parenchymal PAL, but a large pneumothorax days or weeks after resection is highly concerning for a BPF.

The classic radiographic sign of postpneumonectomy BPF is a decreasing air-fluid level over time (≥ 2 cm), indicating displacement of the postoperative pleural fluid (Fig. 1). During this time, the patient often has a persistent and worsening cough, and is at risk of developing pneumonia in the contralateral lung.⁷¹ All patients suspected of having a BPF should be evaluated with a chest computed tomography scan and flexible bronchoscopy. Saline can be instilled during bronchoscopy to look for bubbling at the staple line. If radiographic and bronchoscopic findings are still equivocal, transthoracic exploration and submersion of the stump under saline for a bubble test under positive pressure ventilation can make the definitive diagnosis.

PRINCIPLES OF MANAGEMENT

If empyema is suspected or confirmed, antibiotics are necessary. Most BPF-associated empyema is monomicrobial, with the most common pathogens being *Staphylococcus* and *Streptococcus* species.⁶³ Next, adequate drainage should be established by placement of a thoracostomy tube and instillation of fibrinolytics if the empyema is loculated.⁷⁸

In postpneumonectomy BPF, care should be taken to avoid spillage of any empyema into the contralateral lung by keeping the patient upright at least at 45° and decubitus on the operative side down if able.⁷¹ After drainage of the pleural space, bronchoscopy should be used to identify the BPF and to assess the viability and length of the bronchial stump. As discussed earlier, thoracoscopy can be paired with bronchoscopy to identify occult BPFs with a saline leak test under positive pressure.

In appropriately selected patients, BPF can be treated via endobronchial therapy, avoiding a major reoperation. Small defects (<5 mm) in patients

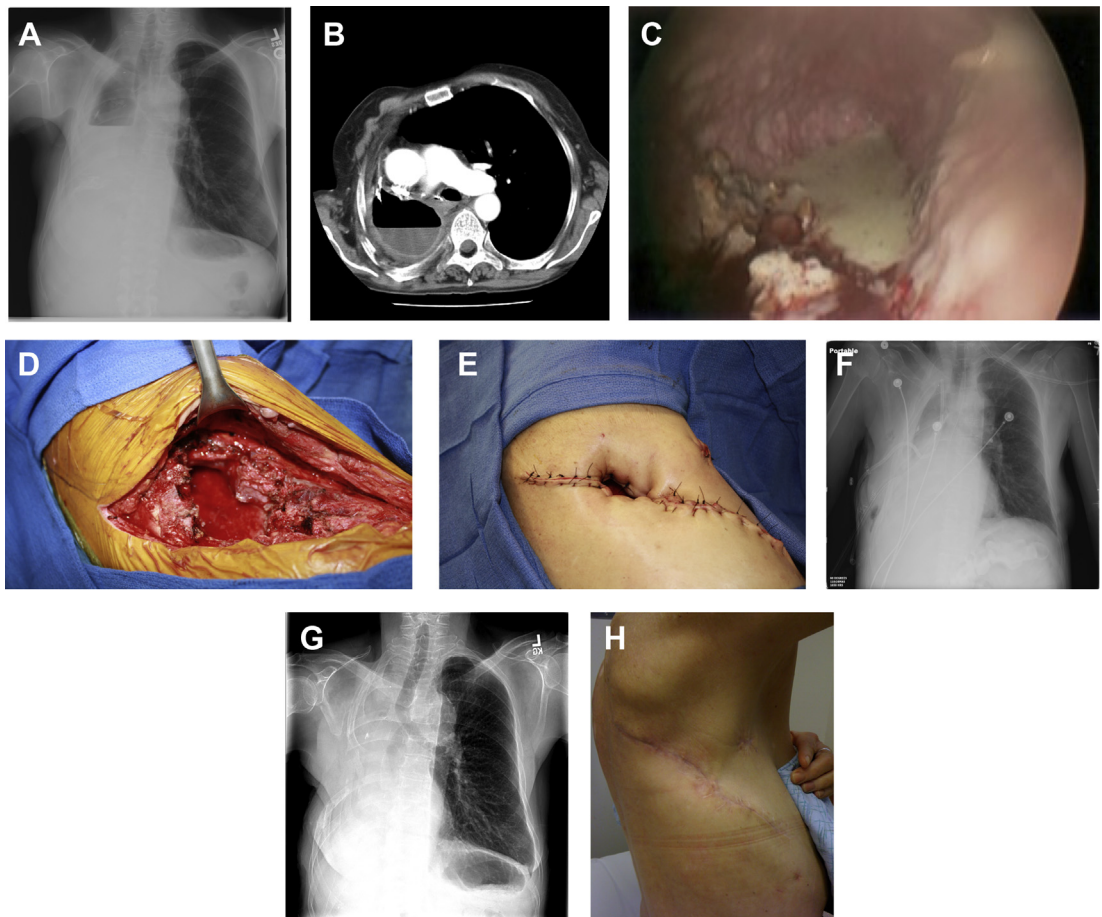

Fig. 1. A 59-year-old woman who underwent right pneumonectomy for adenocarcinoma and 16 years later developed failure to thrive secondary to chronic postpneumonectomy empyema. Chest radiograph at presentation with air-fluid level (A). Computed tomography imaging showing BPF and empyema (B). Empyema intraoperatively (C) during bronchial stump closure with Eloesser thoracostomy window intraoperative dissection (D) and creation (E). She then underwent omental flap and partial chest wall closure with a pleural drainage system 8 weeks after Eloesser thoracostomy window, as seen on chest radiograph (F). She eventually had the drainage system removed with resolution of the BPF and empyema on chest radiograph (G), and chest wall wound closure with latissimus dorsi flap coverage 18 weeks after initial Eloesser thoracostomy window creation (H).

without sepsis can often be managed with endoscopic fibrin glue^{93,94} or silver nitrate.^{64,95} Fibrin glue can have high rates of success, up to 100% after 2 to 3 applications.⁹⁴ Silver nitrate has been shown to have success rates ranging from 80% to 100%.^{64,95} A Japanese case series of 7 patients showed 100% success with bronchoscopic instillation of a polyglycolic acid mesh with fibrin glue over the fistula area.⁹⁶ Most recently, airway stenting has shown considerable success, with 97% first-attempt and 100% second-attempt success rates in a series of 148 patients from China.⁹⁷

Nevertheless, the need for operative reexploration is common, with historical case series indicating rates of greater than 90% and reclosure of the bronchial stump in nearly half of those cases.⁶¹ The need for and success of reoperative

interventions depend on many factors, including early versus late presentation, dehiscence size, length of the bronchial stump, quality of the remnant stump tissue, presence of remnant malignancy at the stump site, and extent of contamination of the ipsilateral pleural cavity or infectious involvement of the contralateral lung.³⁰ In general, early dehiscence tends to be more amenable to immediate repair or stump revision, whereas late dehiscence can be more technically challenging to repair because of diminished tissue quality, development of a matured fistula tract, and significant pleural contamination and scarring.⁷¹ Longer stumps should be trimmed back to healthier tissue leaving a minimum of 3 mm of remnant bronchial stump length,⁹⁸ and, if there is insufficient length for a new staple line, then direct suture repair

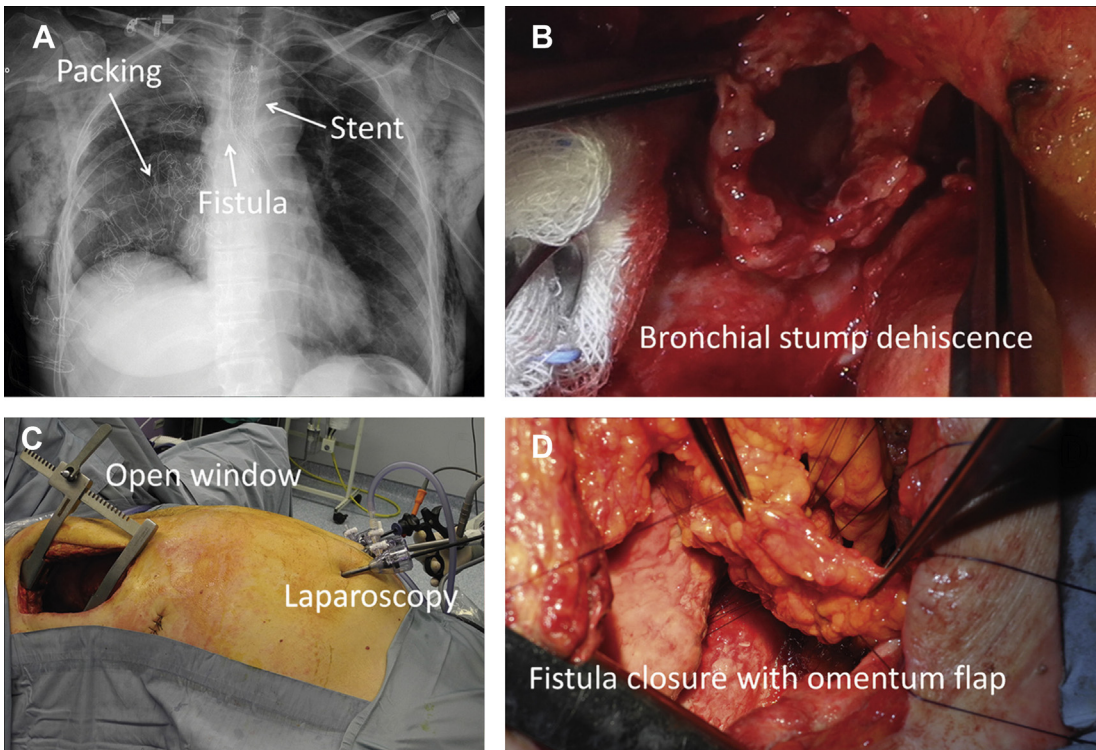

Fig. 2. Repair of a BPF in a staged fashion starting with placement of a conical stent to exclude the fistula from airflow (A), open thoracotomy pleural washout and packing with antibiotic-soaked gauzes (B), followed by laparoscopic omental harvesting (C) and BPF primary closure buttressed with an omental flap (D). (From Andreotti C, Menna C, D'Andrilli A, et al. Multimodal treatment for post-pneumonectomy bronchopleural fistula associated with empyema. *Ann Thorac Surg.* 2018;106(6):e338; with permission.)

should be performed with absorbable, monofilament, pledgeted sutures with vascularized tissue buttressing.⁷¹ Dehiscence of greater than 50% of the bronchial stump is associated with dramatically delayed time to successful stump closure.⁹⁹ A recent South Korean case suggests empiric musculocutaneous flap coverage of any BPF with dehiscence of 1 cm or greater.¹⁰⁰ Repair of a late dehiscence is often impractical because extensive dissection of the stump can be risky. Tissue transfers into the pleural cavity (muscle or omental flaps) can cover the bronchial stump and eliminate the persistent pleural space (Fig. 2).

In patients unable to tolerate bronchial stump revision or if early repair fails, open window thoracostomy (OWT) should be considered because adequate drainage allows most fistulae to close over time. An OWT, such as the Eloesser flap, is created by removal of a portion of 2 or 3 ribs at the most dependent portion of the empyema cavity with marsupialization of the subcutaneous tissues/skin flaps to the pleura, with success rates as high as 60% to 90%^{22,101,102} (see Fig. 1). The original Eloesser flap was expanded to a 2-stage Clagett procedure

wherein, after adequate drainage, serial operative debridements, and local wound care, intrapleural antibiotic solution is instilled with definitive chest wall closure.¹⁰³ Obliteration of the pleural cavity can also be aided with muscular or omental flap transposition. Almost any nearby vascularized tissue pedicle can be used for buttressing, but common options include muscle flaps (latissimus dorsi, serratus anterior, intercostal),¹⁰⁴ parietal pleura,¹⁰⁵ pericardium,¹⁰⁶ pericardial fat,¹⁰⁷ pericardiophrenic graft,¹⁰⁷ azygos vein on the right side,¹⁰⁵ rectus abdominis myocutaneous flaps,¹⁰⁸ and omentum,^{109,110} which can be harvested from a thoracotomy through a transdiaphragmatic approach.¹¹¹

The duration of OWT is patient dependent and depends on response to antibiotic therapy, obliteration of the empyema cavity, nutrition status, and strict adherence to tobacco cessation efforts.⁹⁸ A recent Italian case series had a median duration of OWT of 5 months (range, 3–9 months) and found that early OWT creation increased the success of BPF healing.¹⁰¹ Despite these encouraging results, other contemporary case series report dismal long-term survival after OWT of only 8%

at 4 years,⁷⁸ and ongoing packing of an open thoracic wound is often poorly tolerated by patients.¹¹²

Recently, OWT has been paired with vacuum-assisted closure devices to improve patient tolerance of wound care and healing time.¹¹³ In addition, the recent Swiss experience has shown success in reducing mean time to OWT closure to 8 days using a modified Clagett process with povidone-iodine-soaked sponge packing changed in the operating room every 48 hours to allow for serial debridements, leading to a 100% OWT closure success rate with 0% 3-month mortality.⁶⁶ For BPF after partial lung resection, a last resort can be completion lobectomy or bilobectomy to ensure bronchial stump closure at a level of the bronchial tree with healthy tissue. Main bronchial stump revision sometimes is best accomplished through a transsternal transpericardial approach to the carina, especially for left-sided and long-stump BPFs. This approach provides an uninfected and noninflamed operative field.¹¹⁴ More recent case series have shown considerable success in managing BPF with thoracoscopic debridement and stump revision, obviating OWT in many patients.^{70,115,116}

Evidence on the benefit of EBV placement in aiding BPF closure is emerging, although the data are limited to small case series. These 1-way valves limit airflow into the pleural space while allowing backflow of mucus and air.¹¹⁷ EBV placement is most commonly used for persistent pneumothorax secondary to PAL as opposed to BPF with concomitant empyema; however, use in BPF is gaining traction.¹¹⁸ One series of 3 critically ill mechanically ventilated patients with BPF found immediate air leak resolution after EBV placement followed by BPF resolution and extubation within 5 to 13 days and good long-term survival.¹¹⁹ Other case reports have shown recovery from BPF in patients on extracorporeal membrane oxygenation¹²⁰ as well as in severe cystic fibrosis as a bridge to lung transplant.¹²¹

SUMMARY

PAL is common after lung resection but is usually managed with continued pleural drainage until resolution. Additional management options include blood patch administration, chemical pleurodesis, and 1-way EBV placement. BPF is rarer but significant because it is associated with a high mortality caused by development of concomitant empyema. BPF should be confirmed with bronchoscopy, which may allow bronchoscopic intervention. However, early operative

intervention, especially when diagnosed early, with transthoracic stump revision or OWT may ultimately expedite BPF closure and improve survival.

DISCLOSURE

The authors have nothing to disclose.

REFERENCES

1. Mueller MR, Marzluf BA. The anticipation and management of air leaks and residual spaces post lung resection. *J Thorac Dis* 2014;6(3):271–84.
2. Kozower BD. 42 - Complications of thoracic surgical procedures. In: LoCicero J, Feins RH, Colson YL, et al, editors. *Shields' general thoracic surgery*. 8th edition. Philadelphia: Lippincott Williams & Wilkins; 2019. p. 573–85.
3. Cerfolio RJ. Advances in thoracostomy tube management. *Surg Clin North Am* 2002;82(4):833–48, vii.
4. Cerfolio RJ, Bass C, Katholi CR. Prospective randomized trial compares suction versus water seal for air leaks. *Ann Thorac Surg* 2001;71(5):1613–7.
5. Gilbert S, McGuire AL, Maghera S, et al. Randomized trial of digital versus analog pleural drainage in patients with or without a pulmonary air leak after lung resection. *J Thorac Cardiovasc Surg* 2015;150(5):1243–51.
6. Seder CW, Basu S, Ramsay T, et al. A prolonged air leak score for lung cancer resection: an analysis of the STS GTSD. *Ann Thorac Surg* 2019;108(5):1478–83.
7. Cerfolio RJ, Pickens A, Bass C, et al. Fast-tracking pulmonary resections. *J Thorac Cardiovasc Surg* 2001;122(2):318–24.
8. Abolhoda A, Liu D, Brooks A, et al. Prolonged air leak following radical upper lobectomy: An analysis of incidence and possible risk factors. *Chest* 1998;113(6):1507–10.
9. Yoo A, Ghosh SK, Danker W, et al. Burden of air leak complications in thoracic surgery estimated using a national hospital billing database. *Clinicoecon Outcomes Res* 2017;9:373–83.
10. Zhao K, Mei J, Xia C, et al. Prolonged air leak after video-assisted thoracic surgery lung cancer resection: Risk factors and its effect on postoperative clinical recovery. *J Thorac Dis* 2017;9(5):1219–25.
11. DeCamp MM, Blackstone EH, Naunheim KS, et al. Patient and surgical factors influencing air leak after lung volume reduction surgery: lessons learned from the national emphysema treatment trial. *Ann Thorac Surg* 2006;82(1):197–206.
12. Wood D, Lauer L, Layton A, et al. Prolonged length of stay associated with air leak following pulmonary

- resection has a negative impact on hospital margin. *Clinicoecon Outcomes Res* 2016.
13. Elsayed H, McShane J, Shackcloth M. Air leaks following pulmonary resection for lung cancer: Is it a patient or surgeon related problem? *Ann R Coll Surg Engl* 2012.
 14. Varela G, Jiménez MF, Novoa N, et al. Estimating hospital costs attributable to prolonged air leak in pulmonary lobectomy. *Eur J Cardiothoracic Surg* 2005.
 15. Brunelli A, Xiume F, Al Refai M, et al. Air leaks after lobectomy increase the risk of empyema but not of cardiopulmonary complications: A case-matched analysis. *Chest* 2006.
 16. Sánchez PG, Vendrame GS, Madke GR, et al. Lobectomy for treating bronchial carcinoma: Analysis of comorbidities and their impact on postoperative morbidity and mortality. *J Bras Pneumol* 2006.
 17. Dugan KC, Laxmanan B, Murgu S, et al. Management of persistent air leaks. *Chest* 2017.
 18. Brown LM, Thibault DP, Kosinski AS, et al. Re-admission after lobectomy for lung cancer. *Ann Surg* 2019;1. Available at: <http://insights.ovid.com/crossref?an=00000658-900000000-94927>. Accessed November 16, 2019.
 19. Jiang L, Jiang G, Zhu Y, et al. Risk factors predisposing to prolonged air leak after video-assisted thoracoscopic surgery for spontaneous pneumothorax. *Ann Thorac Surg* 2014.
 20. Brunelli A, Monteverde M, Borri A, et al. Predictors of prolonged air leak after pulmonary lobectomy. *Ann Thorac Surg* 2004.
 21. Ciccone AM, Meyers BF, Guthrie TJ, et al. Long-term outcome of bilateral lung volume reduction in 250 consecutive patients with emphysema. *J Thorac Cardiovasc Surg* 2003.
 22. Zanotti G, Mitchell JD. Bronchopleural fistula and empyema after anatomic lung resection. *Thorac Surg Clin* 2015;25(4):421–7.
 23. Olcmen A, Gunluoglu MZ, Demir A, et al. Role and outcome of surgery for pulmonary tuberculosis. *Asian Cardiovasc Thorac Ann* 2006.
 24. Lang-Lazdunski L, Offredo C, Le Pimpec-Barthes F, et al. Pulmonary resection for *Mycobacterium xenopi* pulmonary infection. *Ann Thorac Surg* 2001.
 25. Gómez-Caro A, Calvo MJR, Lanzas JT, et al. The approach of fused fissures with fissureless technique decreases the incidence of persistent air leak after lobectomy. *Eur J Cardiothoracic Surg* 2007.
 26. Okereke I, Murthy SC, Alster JM, et al. Characterization and importance of air leak after lobectomy. *Ann Thorac Surg* 2005.
 27. Lee L, Hanley SC, Robineau C, et al. Estimating the risk of prolonged air leak after pulmonary resection using a simple scoring system. *J Am Coll Surg* 2011.
 28. Rivera C, Bernard A, Falcoz PE, et al. Characterization and prediction of prolonged air leak after pulmonary resection: A nationwide study setting up the index of prolonged air leak. *Ann Thorac Surg* 2011.
 29. Algar FJ, Alvarez A, Aranda JL, et al. Prediction of early bronchopleural fistula after pneumonectomy: A multivariate analysis. *Ann Thorac Surg* 2001.
 30. Wright CD, Wain JC, Mathisen DJ, et al. Postpneumonectomy bronchopleural fistula after sutured bronchial closure: Incidence, risk factors, and management. *J Thorac Cardiovasc Surg* 1996.
 31. Viti A, Soggi L, Congregado M, et al. The everlasting issue of prolonged air leaks after lobectomy for non-small cell lung cancer: A data-driven prevention planning model in the era of minimally invasive approaches. *J Surg Oncol* 2018.
 32. Brunelli A, Varela G, Refai M, et al. A scoring system to predict the risk of prolonged air leak after lobectomy. *Ann Thorac Surg* 2010.
 33. Pompili C, Falcoz PE, Salati M, et al. A risk score to predict the incidence of prolonged air leak after video-assisted thoracoscopic lobectomy: An analysis from the European Society of Thoracic Surgeons database. *J Thorac Cardiovasc Surg* 2017.
 34. Orsini B, Baste JM, Gossot D, et al. Index of prolonged air leak score validation in case of video-assisted thoracoscopic surgery anatomical lung resection: Results of a nationwide study based on the French national thoracic database, EPITHOR. *Eur J Cardiothoracic Surg* 2015.
 35. Attaar A, Winger DG, Luketich JD, et al. A clinical prediction model for prolonged air leak after pulmonary resection. *J Thorac Cardiovasc Surg* 2017.
 36. Oh SG, Jung Y, Jheon S, et al. Postoperative air leak grading is useful to predict prolonged air leak after pulmonary lobectomy. *J Cardiothorac Surg* 2017.
 37. Takamochi K, Imashimizu K, Fukui M, et al. Utility of objective chest tube management after pulmonary resection using a digital drainage system. *Ann Thorac Surg* 2017.
 38. Brunelli A, Cassivi SD, Salati M, et al. Digital measurements of air leak flow and intrapleural pressures in the immediate postoperative period predict risk of prolonged air leak after pulmonary lobectomy. *Eur J Cardio-thoracic Surg* 2011.
 39. Goto M, Aokage K, Sekihara K, et al. Prediction of prolonged air leak after lung resection using continuous log data of flow by digital drainage system. *Gen Thorac Cardiovasc Surg* 2019.
 40. Yeung C, Ghazel M, French D, et al. Forecasting pulmonary air leak duration following lung surgery using transpleural airflow data from a digital pleural drainage device. *J Thorac Dis* 2018.
 41. Rocco G, Brunelli A, Rocco R. Suction or nonsuction: how to manage a chest tube after pulmonary resection. *Thorac Surg Clin* 2017.

42. Cerfolio RJ, Bryant AS. The management of chest tubes after pulmonary resection. *Thorac Surg Clin* 2010.
43. Marshall MB, Deeb ME, Bleier JIS, et al. Suction vs water seal after pulmonary resection: A randomized prospective study. *Chest* 2002.
44. Cerfolio RJ, Bryant AS, Singh S, et al. The management of chest tubes in patients with a pneumothorax and an air leak after pulmonary resection. *Chest* 2005.
45. Coughlin SM, Emmerton-Coughlin HMA, Malthaner R. Management of chest tubes after pulmonary resection: A systematic review and meta-analysis. *Can J Surg* 2012.
46. Toloza EM, Harpole DH. Intraoperative techniques to prevent air leaks. *Chest Surg Clin N Am* 2002.
47. Varela G, Jiménez MF, Novoa N. Portable chest drainage systems and outpatient chest tube management. *Thorac Surg Clin* 2010.
48. Brims FJH, Maskell NA. Ambulatory treatment in the management of pneumothorax: A systematic review of the literature. *Thorax* 2013.
49. Towe CW, Khil A, Ho VP, et al. Early discharge after lung resection is safe: 10-year experience. *J Thorac Dis* 2018.
50. Linden PA, Perry Y, Worrell S, et al. Postoperative day 1 discharge after anatomic lung resection: A Society of Thoracic Surgeons database analysis. *J Thorac Cardiovasc Surg* 2019.
51. Rosen JE, Salazar MC, Dharmarajan K, et al. Length of stay from the hospital perspective: practice of early discharge is not associated with increased readmission risk after lung cancer surgery. *Ann Surg* 2017.
52. Reinersman JM, Allen MS, Blackmon SH, et al. Analysis of patients discharged from the hospital with a chest tube in place. *Ann Thorac Surg* 2018.
53. Jabłoński S, Kordiak J, Wcisto S, et al. Outcome of pleurodesis using different agents in management prolonged air leakage following lung resection. *Clin Respir J* 2018.
54. Özpolat B. Autologous blood patch pleurodesis in the management of prolonged air leak. *Thorac Cardiovasc Surg* 2010.
55. Travaline JM, McKenna RJ, De Giacomo T, et al. Treatment of persistent pulmonary air leaks using endobronchial valves. *Chest* 2009.
56. Gillespie CT, Serman DH, Cerfolio RJ, et al. Endobronchial valve treatment for prolonged air leaks of the lung: A case series. *Ann Thorac Surg* 2011.
57. Reed MF, Gilbert CR, Taylor MD, et al. Endobronchial valves for challenging air leaks. *Ann Thorac Surg* 2015.
58. Firlinger I, Stubenberger E, Müller MR, et al. Endoscopic one-way valve implantation in patients with prolonged air leak and the use of digital air leak monitoring. *Ann Thorac Surg* 2013.
59. Cerfolio RJ. The incidence, etiology, and prevention of postresectional bronchopleural fistula. *Semin Thorac Cardiovasc Surg* 2001;13(1):3–7.
60. Nagahiro I, Aoe M, Sano Y, et al. Bronchopleural fistula after lobectomy for lung cancer. *Asian Cardiovasc Thorac Ann* 2007.
61. Sirbu H, Busch T, Aleksic I, et al. Bronchopleural fistula in the surgery of non-small cell lung cancer: incidence, risk factors, and management. *Ann Thorac Cardiovasc Surg* 2001;7(6):330–6.
62. Fuso L, Varone F, Nachira D, et al. Incidence and management of post-lobectomy and pneumonectomy bronchopleural fistula. *Lung* 2016.
63. Stern JB, Fournel L, Wyplosz B, et al. Early and delayed post-pneumonectomy empyemas: Microbiology, management and prognosis. *Clin Respir J* 2018.
64. Boudaya MS, Smadhi H, Zribi H, et al. Conservative management of postoperative bronchopleural fistulas. *J Thorac Cardiovasc Surg* 2013.
65. Zaheer S, Allen MS, Cassivi SD, et al. Postpneumonectomy empyema: results after the Clagett procedure. *Ann Thorac Surg* 2006.
66. Schneiter D, Grodzki T, Lardinois D, et al. Accelerated treatment of postpneumonectomy empyema: A binational long-term study. *J Thorac Cardiovasc Surg* 2008.
67. Alexiou C, Beggs D, Rogers ML, et al. Pneumonectomy for non-small cell lung cancer: Predictors of operative mortality and survival. *Eur J Cardiothoracic Surg* 2001.
68. Hu XF, Duan L, Jiang GN, et al. A clinical risk model for the evaluation of bronchopleural fistula in non-small cell lung cancer after pneumonectomy. *Ann Thorac Surg* 2013.
69. Jichen QV, Chen G, Jiang G, et al. Risk factor comparison and clinical analysis of early and late bronchopleural fistula after non-small cell lung cancer surgery. *Ann Thorac Surg* 2009.
70. Bribriescio A, Patterson GA. Management of post-pneumonectomy bronchopleural fistula: from thoracoplasty to transsternal closure. *Thorac Surg Clin* 2018.
71. Brown LM, Vallieres E. 57 - Postsurgical empyema. In: LoCicero J, Feins RH, Colson YL, et al, editors. *Shields' general thoracic surgery*. 8th edition. Philadelphia: Lippincott Williams & Wilkins; 2019. p. 746–54.
72. Vallières E. Management of empyema after lung resections (pneumonectomy/lobectomy). *Chest Surg Clin N Am* 2002.
73. Wain JC. Management of late postpneumonectomy empyema and bronchopleural fistula. *Chest Surg Clin N Am* 1996;6(3):529–41. Available at: <https://www.ncbi.nlm.nih.gov/pubmed/8818420>. Accessed November 17, 2019.
74. Di Maio M, Perrone F, Deschamps C, et al. A meta-analysis of the impact of bronchial stump coverage

- on the risk of bronchopleural fistula after pneumonectomy. *Eur J Cardiothoracic Surg* 2015;48(2): 196–200.
75. Pforr A, Pagès PB, Baste JM, et al. A predictive score for bronchopleural fistula established using the French database epithor. *Ann Thorac Surg* 2016.
 76. Duque JL, Ramos G, Castrodeza J, et al. Early complications in surgical treatment of lung cancer: A prospective, multicenter study. *Ann Thorac Surg* 1997.
 77. Li SJ, Fan J, Zhou J, et al. Diabetes mellitus and risk of bronchopleural fistula after pulmonary resections: a meta-analysis. *Ann Thorac Surg* 2016; 102(1):328–39.
 78. Mazzella A, Pardolesi A, Maisonneuve P, et al. Bronchopleural fistula after pneumonectomy: risk factors and management, focusing on open-window thoracostomy. *Semin Thorac Cardiovasc Surg* 2018.
 79. Puri V, Tran A, Bell JM, et al. Completion pneumonectomy: outcomes for benign and malignant indications. *Ann Thorac Surg* 2013.
 80. Okuda M, Go T, Yokomise H. Risk factor of bronchopleural fistula after general thoracic surgery: review article. *Gen Thorac Cardiovasc Surg* 2017.
 81. Fujimoto T, Zaboura G, Fechner S, et al. Completion pneumonectomy: current indications, complications, and results. *J Thorac Cardiovasc Surg* 2001.
 82. Al-Kattan K, Goldstraw P. Completion pneumonectomy: indications and outcome. *J Thorac Cardiovasc Surg* 1995.
 83. Miller DL, Deschamps C, Jenkins GD, et al. Completion pneumonectomy: Factors affecting operative mortality and cardiopulmonary morbidity. *Ann Thorac Surg* 2002.
 84. Hamaji M, Chen-Yoshikawa TF, Date H. Completion pneumonectomy and auto-transplantation for bronchopleural fistula. *J Thorac Cardiovasc Surg* 2019.
 85. Shapiro M, Swanson SJ, Wright CD, et al. Predictors of major morbidity and mortality after pneumonectomy utilizing the society for thoracic surgeons general thoracic surgery database. *Ann Thorac Surg* 2010.
 86. Rivera C, Arame A, Pricopi C, et al. Pneumonectomy for benign disease: Indications and postoperative outcomes, a nationwide study. *Eur J Cardiothoracic Surg* 2015.
 87. Reed CE. Pneumonectomy for chronic infection: Fraught with danger? *Ann Thorac Surg* 1995.
 88. Kobayashi S, Karube Y, Nishihira M, et al. Postoperative pyothorax a risk factor for acute exacerbation of idiopathic interstitial pneumonia following lung cancer resection. *Gen Thorac Cardiovasc Surg* 2016.
 89. Siegenthaler MP, Pisters KM, Merriman KW, et al. Preoperative chemotherapy for lung cancer does not increase surgical morbidity. *Ann Thorac Surg* 2001.
 90. Li S, Fan J, Liu J, et al. Neoadjuvant therapy and risk of bronchopleural fistula after lung cancer surgery: A systematic meta-analysis of 14 912 patients. *Jpn J Clin Oncol* 2016.
 91. Yamamoto R, Tada H, Kishi A, et al. Effects of preoperative chemotherapy and radiation therapy on human bronchial blood flow. *J Thorac Cardiovasc Surg* 2000.
 92. Inui K, Takahashi Y, Hasegawa S, et al. Effect of preoperative irradiation on wound healing after bronchial anastomosis in mongrel dogs. *J Thorac Cardiovasc Surg* 1993.
 93. Hollaus PH, Lax F, Janakiev D, et al. Endoscopic treatment of postoperative bronchopleural fistula: Experience with 45 cases. *Ann Thorac Surg* 1998.
 94. Tsunozuka Y, Sato H, Tsukioka T, et al. A new instrument for endoscopic gluing for bronchopleural fistulae. *Ann Thorac Surg* 1999.
 95. Stratakos G, Zuccatosta L, Porfyridis I, et al. Silver nitrate through flexible bronchoscope in the treatment of bronchopleural fistulae. *J Thorac Cardiovasc Surg* 2009.
 96. Yamamoto S, Endo S, Minegishi K, et al. Polyglycolic acid mesh occlusion for postoperative bronchopleural fistula. *Asian Cardiovasc Thorac Ann* 2015.
 97. Han X, Yin M, Li L, et al. Customized airway stenting for bronchopleural fistula after pulmonary resection by interventional technique: single-center study of 148 consecutive patients. *Surg Endosc* 2018.
 98. Little VR. Management of post-pneumonectomy bronchopleural fistula: a roadmap for rescue. *Semin Thorac Cardiovasc Surg* 2018.
 99. Gómez JMN, Carbajo MC, Concha DV, et al. Conservative treatment of post-lobectomy bronchopleural fistula. *Interact Cardiovasc Thorac Surg* 2012.
 100. Park JS, Eom JS, Choi SH, et al. Use of a serratus anterior musculocutaneous flap for surgical obliteration of a bronchopleural fistula. *Interact Cardiovasc Thorac Surg* 2015.
 101. Massera F, Robustellini M, Della Pona C, et al. Open window thoracostomy for pleural empyema complicating partial lung resection. *Ann Thorac Surg* 2009;87. <https://doi.org/10.1016/j.athoracsur.2008.12.003>.
 102. Regnard JF, Alifano M, Puyo P, et al. Open window thoracostomy followed by intrathoracic flap transposition in the treatment of empyema complicating pulmonary resection. *J Thorac Cardiovasc Surg* 2000.
 103. Clagett OT, Geraci JE. A procedure for the management of postpneumonectomy empyema. *J Thorac Cardiovasc Surg* 1963.

104. Babu AN, Mitchell JD. Technique of muscle flap harvest for intrathoracic use. *Oper Tech Thorac Cardiovasc Surg* 2010.
105. Anderson TM, Miller JI. Use of pleura, azygos vein, pericardium, and muscle flaps in tracheobronchial surgery. *Ann Thorac Surg* 1995.
106. Taghavi S, Marta GM, Lang G, et al. Bronchial stump coverage with a pedicled pericardial flap: An effective method for prevention of postpneumectomy bronchopleural fistula. *Ann Thorac Surg* 2005.
107. Anderson TM, Miller JI. Surgical technique and application of pericardial fat pad and pericardiophrenic grafts. *Ann Thorac Surg* 1995.
108. Fricke A, Bannasch H, Klein HF, et al. Pedicled and free flaps for intrathoracic fistula management. *Eur J Cardiothorac Surg* 2017.
109. Shrager JB, Wain JC, Wright CD, et al. Omentum is highly effective in the management of complex cardiothoracic surgical problems. *J Thorac Cardiovasc Surg* 2003.
110. Boulton BJ, Force S. The technique of omentum harvest for intrathoracic use. *Oper Tech Thorac Cardiovasc Surg* 2010.
111. D'Andrilli A, Ibrahim M, Andreetti C, et al. Transdiaphragmatic Harvesting of the Omentum Through Thoracotomy for Bronchial Stump Reinforcement. *Ann Thorac Surg* 2009.
112. Begum SSS, Papagiannopoulos K. The use of vacuum-assisted wound closure therapy in thoracic operations. *Ann Thorac Surg* 2012.
113. Karapinar K, Saydam Ö, Metin M, et al. Experience with vacuum-assisted closure in the management of postpneumectomy empyema: an analysis of eight cases. *Thorac Cardiovasc Surg* 2016.
114. Ginsberg RJ, Saborio DV. Management of the recalcitrant postpneumectomy bronchopleural fistula: The transsternal transpericardial approach. *Semin Thorac Cardiovasc Surg* 2001.
115. Galetta D, Spaggiari L. Video-thoroscopic management of postpneumectomy empyema. *Thorac Cardiovasc Surg* 2018.
116. Scarci M, Abah U, Solli P, et al. EACTS expert consensus statement for surgical management of pleural empyema. *Eur J Cardiothorac Surg* 2015.
117. Leiter N, Pickering EM, Sangwan YS, et al. Intra-pleural therapy for empyema in the setting of a bronchopleural fistula: a novel use of an intrabronchial valve. *Ann Thorac Surg* 2018.
118. Ding M, Gao YD, Zeng XT, et al. Endobronchial one-way valves for treatment of persistent air leaks: a systematic review. *Respir Res* 2017.
119. Kalatoudis H, Nikhil M, Zeid F, et al. Bronchopleural fistula resolution with endobronchial valve placement and liberation from mechanical ventilation in acute respiratory distress syndrome: a case series. *Case Rep Crit Care* 2017.
120. Brichon PY, Poquet C, Arvieux C, et al. Successful treatment of a life-threatening air leakage, complicating severe abdominal sepsis, with a one-way endobronchial valve. *Interact Cardiovasc Thorac Surg* 2012.
121. Fischer W, Feller-Kopman D, Shah A, et al. Endobronchial valve therapy for pneumothorax as a bridge to lung transplantation. *J Hear Lung Transplant* 2012.