Gene of the month: *IDH1*

Cassandra Bruce-Brand,[1,2] Dhirendra Govender [ID] [3,4]

[1]Division of Anatomical Pathology, Stellenbosch University Faculty of Medicine and Health Sciences, Cape Town, Western Cape, South Africa
[2]Anatomical Pathology, National Health Laboratory Service, Tygerberg Hospital, Cape Town, Western Cape, South Africa
[3]Anatomical Pathology, Pathcare Cape Town, Cape Town, South Africa
[4]Division of Anatomical Pathology, University of Cape Town, Cape Town, Western Cape, South Africa

Correspondence to
Dr Cassandra Bruce-Brand, Division of Anatomical Pathology, Stellenbosch University Faculty of Medicine and Health Sciences, Cape Town 7602, South Africa; cassandra.bruce-bran@nhls.ac.za

Check for updates

ABSTRACT

Isocitrate dehydrogenase 1 (*IDH1*) encodes a protein which catalyses the oxidative decarboxylation of isocitrate to α-ketoglutarate. Mutant IDH1 favours the production of 2-hydroxyglutarate, an oncometabolite with multiple downstream effects which promote tumourigenesis. *IDH1* mutations have been described in a number of neoplasms most notably low-grade diffuse gliomas, conventional central and periosteal cartilaginous tumours and cytogenetically normal acute myeloid leukaemia. Post zygotic somatic mutations of *IDH1* characterise the majority of cases of Ollier disease and Maffucci syndrome. *IDH1* mutations are uncommon in epithelial neoplasia but have been described in cholangiocarcinoma.

INTRODUCTION

Isocitrate dehydrogenases (IDHs) are enzymes that catalyse the oxidative decarboxylation of isocitrate to α-ketoglutarate.[1 2] IDH exists in three isoforms in humans (IDH1, IDH2 and IDH3).[3] IDH1 (cytosolic) and IDH2 (mitochondrial) are nicotinamide adenine dinucleotide phosphate (NADP$^+$) dependent while IDH3 (mitochondrial) participates in the citric acid cycle and is nicotinamide adenine dinucleotide (NAD$^+$) dependent. IDH1 and IDH2 are the isoforms implicated in tumourigenesis. Mutations in *IDH2* occur in up to 40% of angio-immunoblastic T-cell lymphoma[4] and occur more frequently in cytogenetically normal acute myeloid leukaemia (AML) than *IDH1* mutations.[5] *IDH2* mutations are also implicated in a subset of chondrosarcoma,[6] cholangiocarcinoma[7] and low-grade diffuse gliomas.[8 9] This review will focus on IDH1.

STRUCTURE

The *IDH1* gene is located at chromosome 2q34 and contains 10 exons that span 18.9 kb.[10 11] It encodes the IDH1 protein which comprises 414 amino acids with a molecular mass of 46.7 kD and is located within cytoplasm and peroxisomes.[1 12] IDH1 is a homodimer comprising two hydrophilic active sites and two protein subunits or monomers.[13] Each monomer is made up of a large domain, a small domain and a clasp domain with two clefts (figure 1).[13] The deep cleft which lies between the large domain and small domain of one monomer and the small domain of the second monomer forms the active NADP$^+$ binding site.[13]

FUNCTION

As discussed above, IDH1 catalyses the oxidative decarboxylation of isocitrate to α-ketoglutarate (figure 2).[1 2] This process is NADP$^+$ dependent and results in reduced nicotinamide adenine dinucleotide phosphate (NADPH).[1] This reaction is reversible under physiological conditions.[14] Production of cytoplasmic NADPH reduces intracellular oxidative stress while α-ketoglutarate maintains DNA and histone proteins in a demethylated state.[13 15 16] IDH1 generates the NADPH required for cholesterol and fatty acid biosynthesis and plays a critical role in glucose-stimulated insulin secretion.[11 17] Acetyl-coenzyme A synthesis from α-ketoglutarate under hypoxic conditions is required for lipogenesis.[18]

MUTANT IDH1

IDH1 mutations are heterozygous oncogenic gain of function mutations resulting in one mutant and one wild-type allele.[19] Recurrent missense mutations lead to a single amino-acid substitution of arginine at codon 132 in exon 4.[19] The most common mutation variants include p.R132H and p.R132S although p.R132C, p.R132G and p.R132L have also been described.[20 21] Mutation decreases the binding affinity of the active sites for isocitrate and increases their affinity for NADPH thereby impairing decarboxylation of isocitrate (the 'forward' reaction).[14] The 'reverse' reaction is favoured but incomplete when IDH1 is mutated resulting in the production of the R-enantiomer of 2-hydroxyglutarate (2HG), an oncometabolite (figure 2).[14 22] Furthermore, mutant IDH1 (mIDH1) production of (R)-2HG is enhanced by coexpression of wild-type IDH1 which provides the α-ketoglutarate substrate required for the reaction.[14 23] Production of the R-enantiomer of 2HG has numerous downstream effects which promote tumourigenesis including inhibition of histone demethylation. The latter inhibits differentiation of progenitor cells and stimulates Egl nine homolog 1 which leads to diminished hypoxia-inducible factor.[23 24] *IDH1* mutation also results in a global DNA hypermethylator signature through inhibition of the ten-eleven translocation family and the Jumonji family of histone lysine demethylases.[23–26]

GLIOMAS

The overwhelming majority of WHO grade II or III diffuse gliomas (diffuse astrocytoma, anaplastic astrocytoma, oligodendroglioma, anaplastic oligodendroglioma) demonstrate *IDH1* or *IDH2* mutations.[8 9 20 27] The majority of glioblastomas (WHO Grade IV) are *IDH*-wild type; however, those arising from low-grade gliomas (so-called secondary glioblastomas) are *IDH* mutant.[9 27 28] In keeping with this, *IDH*-mutant glioblastomas occur in younger patients and demonstrate a better prognosis than wild-type tumours.[20] The latest WHO classification of central nervous system tumours update of 2016 classifies glial tumours using an
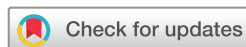

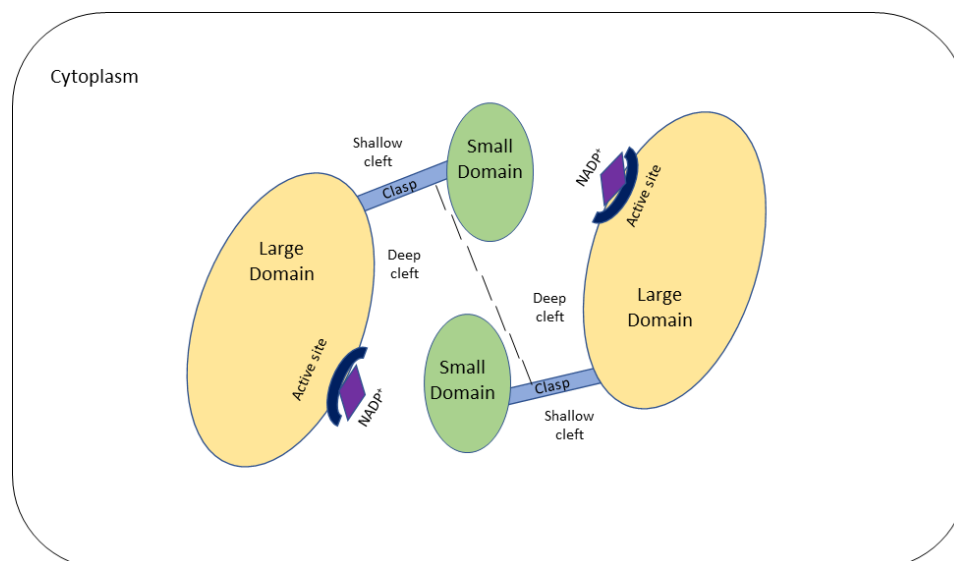

Figure 1 Simplified schematic representation of isocitrate dehydrogenase (IDH1) in its open, inactive state. The IDH1 protein comprises two monomers which each consist of a large domain, small domain and clasp domain. Two clefts are present on either side of the clasp domain: a shallow and a deep cleft. The deep cleft lies between the large and small domain of one monomer and the small domain of the second monomer. The deep cleft contains the active binding site for $NADP^+$. The two clasp regions join the two monomers together. $NADP^+$, nicotinamide adenine dinucleotide phosphate.

integrated genotype–phenotype approach based on the presence or absence of *IDH* mutation (*IDH* mutant or *IDH* wild type).[29] The *IDH1* R132H mutation is the most common in this setting (90% of *IDH* mutations) and an immunohistochemical stain against the mutant-specific antigen (R132H-mutant *IDH1*) has been developed (figure 3).[30] This has become an essential tool in the workup of glial tumours and may also be used to distinguish a true glial neoplasm from reactive gliosis.[31 32] Positive nuclear and cytoplasmic staining is seen in the majority of cells in *IDH*-mutant tumours.[33] *IDH1* R132H immunohistochemistry should be performed in all diffuse gliomas followed by *IDH1* and *IDH2*

sequencing of all negative low-grade gliomas and glioblastomas in patients younger than 55 years.[34]

CARTILAGINOUS NEOPLASMS

Heterozygous *IDH1* mutations have been demonstrated in 51% of conventional central and periosteal cartilaginous neoplasms including enchondroma, chondrosarcoma (grades 1–3), dedifferentiated chondrosarcoma, periosteal chondroma and periosteal chondrosarcoma.[6] These mutations are absent in peripheral chondrosarcomas (associated with *EXT1* and *EXT2*
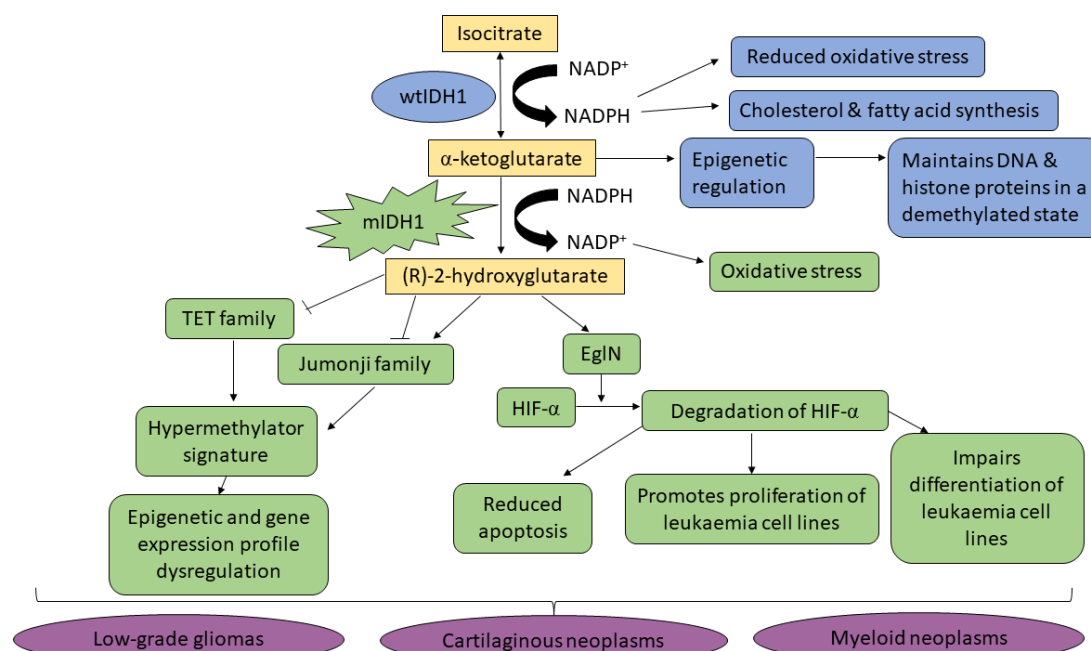

Figure 2 Schematic representation of the function of isocitrate dehydrogenase (IDH1). EgIN, Egl nine homolog 1; HIF, hypoxia-inducible factor; mIDH1, mutant IDH1; NAD, nicotinamide adenine dinucleotide; NADPH, nicotinamide adenine dinucleotide phosphate; wtIDH1, wild-type IDH1.
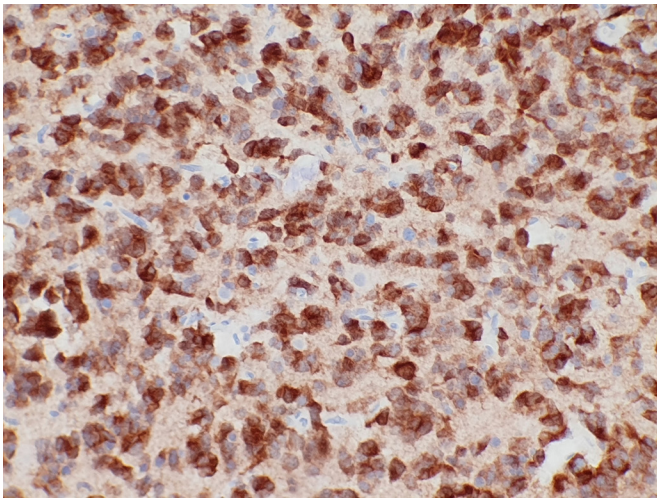

Figure 3 Isocitrate dehydrogenase (IDH1) R132H immunohistochemical stain showing cytoplasmic and nuclear staining confirming an *IDH1*-mutant astrocytoma.

mutations) and osteosarcoma.[6 35] The presence of *IDH1* mutation has been shown to be a useful tool to distinguish chondrosarcoma from chondroblastic osteosarcoma and dedifferentiated chondrosarcoma with osteosarcomatous differentiation from osteosarcoma.[36]

ENCHONDROMATOSIS: OLLIER DISEASE AND MAFFUCCI SYNDROME

Enchondromatosis is a rare heterogenous disorder characterised by the presence of multiple symptomatic intramedullary cartilaginous neoplasms. Ollier disease and Maffucci syndrome are the most common subtypes and are typically non-familial disorders. Both disorders demonstrate multiple enchondromas involving the tubular bones of the limbs with an increased risk for development of secondary chondrosarcoma. Maffucci syndrome is characterised by the addition of soft tissue, visceral or cutaneous haemangiomas particularly spindle cell haemangiomas.[37]

IDH1 mutations have been described in the tumours of 85% of patients with Ollier disease and 81% of those with Maffucci syndrome.[38 39] These postzygotic mutations are present in the enchondromas, chondrosarcomas and spindle cell haemangiomas of the afflicted with identical mutations identified in multiple tumour types from the same patient.[38 39] Mutations described include R132C, R132H and R132G in exon 4.[38 39] Maffucci syndrome shows exclusively R132C mutations. A low frequency of m*IDH1* has been described in normal tissue from these patients.[38]

SPINDLE CELL HAEMANGIOMA

First described as spindle cell haemangioendothelioma, spindle cell haemangioma is now classified as a benign vascular neoplasm based on its excellent prognosis.[40 41] When occurring outside the setting of multiple enchondromas, *IDH1* mutations are seen in 64% of cases, a feature that has not been demonstrated in any other vascular lesions or malformations.[42]

MYELOID NEOPLASMS

m*IDH1* has been reported in AML (7%–14%),[43] acute lymphoblastic leukaemia (5.5%),[44] myelodysplastic syndromes (MDS; 3%)[45] and myeloproliferative neoplasms (MPN). Most *IDH1* mutations described in this setting involve a cysteine or histidine

Table 1 Neoplasia frequently associated with *IDH1* mutations

Neoplasm	Cases with *IDH1* mutation (%)	Most frequent *IDH1* mutation type
Gliomas—low grade, diffuse	80%[8 9 20]	R132H
Cytogenetically normal AML	7%–14%[43]	R132C, R132H
Enchondromas	52% (sporadic) 90% (enchondromatosis)[6 38 39]	R132C, R132H
Spindle cell haemangioma	64%[42]	R132C
Cholangiocarcinoma	20%–35%[7 51]	R132C, R132L, R132G, R132S

AML, acute myeloid leukaemia; IDH, isocitrate dehydrogenase.

substitution for arginine at R132 (R132C or R132H). *IDH2* mutations are more common than *IDH1* mutations in AML and MDS.[43] m*IDH1* in AML is associated with cytogenetically normal AML, cytogenetically intermediate-risk AML and trisomy 8.[43] Approximately 20% of MPN at leukaemic transformation show *IDH1/2* mutations.[46]

The prognostic significance of *IDH1* mutations in AML has been controversial.[47] A large meta-analysis showed reduced overall survival and a lower rate of complete remission with cytotoxic chemotherapy.[48] m*IDH1* in MDS has a negative prognostic impact with reduced overall survival and higher rates of leukaemic transformation.[49]

CHOLANGIOCARCINOMA

Cholangiocarcinoma is a malignant tumour arising from biliary tract epithelium and can be classified as intrahepatic or extrahepatic based on anatomical location.[50] The prognosis is poor with most patients demonstrating advanced disease at presentation.[50] *IDH1* mutations occur in 20%–35% of intrahepatic cholangiocarcinoma and only rarely in extrahepatic cholangiocarcinoma.[7 51] Mutations described include R132C, R132L, R132G and R132S.[7]

OTHER NEOPLASMS

Apart from cholangiocarcinoma, *IDH1* mutations are rare in epithelial tumours but have been reported in a small subset of prostate adenocarcinoma (2.5%)[52] and non-small cell lung carcinoma (0.6%).[53] Novel *IDH1* mutations have also been described in one case each of anaplastic thyroid carcinoma (G123R) and follicular thyroid cancer (V71I).[54] Two of 39 malignant melanomas in one study showed *IDH1* mutations, both of which occurred with either *BRAF* or *KIT* mutations.[55] See table 1 for a summary of neoplasms frequently associated with *IDH1* mutations.

TARGETED THERAPY

A number of strategies for targeted therapy in *IDH1* mutant tumours have been investigated including hypomethylating agents, IDH mutant enzyme inhibitors, immunotherapy and BCL-2 inhibition. Preclinical studies have validated the proof of concept that targeted inhibition of *IDH1* mutants results in decreased 2-HG, release of cellular differentiation block and reversal of histone and DNA hypermethylation.[56 57] Four *IDH1* inhibitors are currently under investigation in clinical trials for treatment of AML, gliomas and solid tumours. AG-120 (Ivosidenib, Tibsovo), an oral small-molecule inhibitor of mutant *IDH1*, was shown to have an acceptable safety profile when used as monotherapy for advanced solid tumours.[58] AG-881 (Vorasidenib, an oral pan-mutant *IDH1/2* inhibitor), BAY1436032 and

DS-1001b (both *IDH1* mutant inhibitors) are still under investigation to determine their safety profiles.[59–61]

Take home messages

► Wild-type isocitrate dehydrogenase (IDH1) converts isocitrate to α-ketoglutarate. Mutant IDH1 converts α-ketoglutarate to the R-enantiomer of 2-hydroxyglutarate, an oncometabolite that results in tumourigenesis.

► *IDH1* mutations characterise low-grade diffuse glial neoplasms and are present in glioblastomas arising from low-grade gliomas. These patients have a better prognosis than IDH-wild type glioblastoma.

► Nonfamilial postzygotic *IDH1* mutations are present in the majority of patients with Ollier disease and Maffucci syndrome which results in multiple enchondromas and an increased risk of secondary chondrosarcoma.

► Cytogenetically normal acute myeloid leukaemia and some other myeloid neoplasms demonstrate *IDH1* mutations.

► *IDH1* mutations are also present in cholangiocarcinoma but are rare in other epithelial neoplasms.

ORCID iD
Dhirendra Govender http://orcid.org/0000-0003-1487-8255

REFERENCES

1 Geisbrecht BV, Gould SJ. The human PICD gene encodes a cytoplasmic and peroxisomal NADP(+)-dependent isocitrate dehydrogenase. *J Biol Chem* 1999;274:30527–33.

2 Koshland DE, Walsh K, LaPorte DC. Sensitivity of metabolic fluxes to covalent control. *Curr Top Cell Regul* 1985;27:13–22.

3 Dalziel K. Isocitrate dehydrogenase and related oxidative decarboxylases. *FEBS Lett* 1980;117(Suppl):K45–55.

4 Cairns RA, Iqbal J, Lemonnier F, *et al*. IDH2 mutations are frequent in angioimmunoblastic T-cell lymphoma. *Blood* 2012;119:1901–3.

5 Marcucci G, Maharry K, Wu Y-Z, *et al*. IDH1 and IDH2 gene mutations identify novel molecular subsets within de novo cytogenetically normal acute myeloid leukemia: a cancer and leukemia group B study. *J Clin Oncol* 2010;28:2348–55.

6 Amary MF, Bacsi K, Maggiani F, *et al*. IDH1 and IDH2 mutations are frequent events in central chondrosarcoma and central and periosteal chondromas but not in other mesenchymal tumours. *J Pathol* 2011;224:334–43.

7 Kipp BR, Voss JS, Kerr SE, *et al*. Isocitrate dehydrogenase 1 and 2 mutations in cholangiocarcinoma. *Hum Pathol* 2012;43:1552–8.

8 Hartmann C, Meyer J, Balss J, *et al*. Type and frequency of IDH1 and IDH2 mutations are related to astrocytic and oligodendroglial differentiation and age: a study of 1,010 diffuse gliomas. *Acta Neuropathol* 2009;118:469–74.

9 Yan H, Parsons DW, Jin G, *et al*. IDH1 and IDH2 mutations in gliomas. *N Engl J Med* 2009;360:765–73.

10 Creagan RP, Carritt B, Chen S, *et al*. Chromosome assignments of genes in man using mouse-human somatic cell hybrids: cytoplasmic isocitrate dehydrogenase (IDH 1) and malate dehydrogenase (MDH 1) to chromosomes 2. *Am J Hum Genet* 1974;26:604–13.

11 Shechter I, Dai P, Huo L, *et al*. IDH1 gene transcription is sterol regulated and activated by SREBP-1a and SREBP-2 in human hepatoma HepG2 cells: evidence that IDH1 may regulate lipogenesis in hepatic cells. *J Lipid Res* 2003;44:2169–80.

12 Hamosh A. OMIM, isocitrate dehydrogenase 1. Available: https://www.omim.org/entry/147700

13 Xu X, Zhao J, Xu Z, *et al*. Structures of human cytosolic NADP-dependent isocitrate dehydrogenase reveal a novel self-regulatory mechanism of activity. *J Biol Chem* 2004;279:33946–57.

14 Dang L, White DW, Gross S, *et al*. Cancer-associated IDH1 mutations produce 2-hydroxyglutarate. *Nature* 2009;462:739–44.

15 Molenaar RJ, Radivoyevitch T, Maciejewski JP, *et al*. The driver and passenger effects of isocitrate dehydrogenase 1 and 2 mutations in oncogenesis and survival prolongation. *Biochim Biophys Acta* 2014;1846:326–41.

16 Lee SM, Koh H-J, Park D-C, *et al*. Cytosolic NADP(+)-dependent isocitrate dehydrogenase status modulates oxidative damage to cells. *Free Radic Biol Med* 2002;32:1185–96.

17 Ronnebaum SM, Ilkayeva O, Burgess SC, *et al*. A pyruvate cycling pathway involving cytosolic NADP-dependent isocitrate dehydrogenase regulates glucose-stimulated insulin secretion. *J Biol Chem* 2006;281:30593–602.

18 Metallo CM, Gameiro PA, Bell EL, *et al*. Reductive glutamine metabolism by IDH1 mediates lipogenesis under hypoxia. *Nature* 2012;481:380–4.

19 Liu X, Ling Z-Q. Role of isocitrate dehydrogenase 1/2 (IDH 1/2) gene mutations in human tumors. *Histol Histopathol* 2015;30:1155-–60.

20 Parsons DW, Jones S, Zhang X, *et al*. An integrated genomic analysis of human glioblastoma multiforme. *Science* 2008;321:1807–12.

21 Bleeker FE, Lamba S, Leenstra S, *et al*. IDH1 mutations at residue p.R132 (IDH1(R132)) occur frequently in high-grade gliomas but not in other solid tumors. *Hum Mutat* 2009;30:7–11.

22 Ward PS, Patel J, Wise DR, *et al*. The common feature of leukemia-associated IDH1 and IDH2 mutations is a neomorphic enzyme activity converting alpha-ketoglutarate to 2-hydroxyglutarate. *Cancer Cell* 2010;17:225–34.

23 Lu C, Ward PS, Kapoor GS, *et al*. IDH mutation impairs histone demethylation and results in a block to cell differentiation. *Nature* 2012;483:474–8.

24 Koivunen P, Lee S, Duncan CG, *et al*. Transformation by the (R)-enantiomer of 2-hydroxyglutarate linked to EGLN activation. *Nature* 2012;483:484–8.

25 Turcan S, Rohle D, Goenka A, *et al*. IDH1 mutation is sufficient to establish the glioma hypermethylator phenotype. *Nature* 2012;483:479–83.

26 Xu W, Yang H, Liu Y, *et al*. Oncometabolite 2-hydroxyglutarate is a competitive inhibitor of α-ketoglutarate-dependent dioxygenases. *Cancer Cell* 2011;19:17–30.

27 Balss J, Meyer J, Mueller W, *et al*. Analysis of the IDH1 codon 132 mutation in brain tumors. *Acta Neuropathol* 2008;116:597–602.

28 Brennan CW, Verhaak RGW, McKenna A, *et al*. The somatic genomic landscape of glioblastoma. *Cell* 2013;155:462–77.

29 Louis D, Ohgaki H, Wiestler O, *et al*. *WHO classification of central nervous system tumours*. IARC: Lyon:, 2016.

30 Capper D, Zentgraf H, Balss J, *et al*. Monoclonal antibody specific for IDH1 R132H mutation. *Acta Neuropathol* 2009;118:599–601.

31 Camelo-Piragua S, Jansen M, Ganguly A, *et al*. A sensitive and specific diagnostic panel to distinguish diffuse astrocytoma from astrocytosis: chromosome 7 gain with mutant isocitrate dehydrogenase 1 and p53. *J Neuropathol Exp Neurol* 2011;70:110–5.

32 Capper D, Sahm F, Hartmann C, *et al*. Application of mutant IDH1 antibody to differentiate diffuse glioma from nonneoplastic central nervous system lesions and therapy-induced changes. *Am J Surg Pathol* 2010;34:1199–204.

33 Capper D, Weissert S, Balss J, *et al*. Characterization of R132H mutation-specific IDH1 antibody binding in brain tumors. *Brain Pathol* 2010;20:245–54.

34 Lee S. Diffuse gliomas for nonneuropathologists. *Arch Pathol Lab Med* 2018;142:804–14.

35 Szuhai K, Jennes I, de Jong D, *et al*. Tiling resolution array-CGH shows that somatic mosaic deletion of the EXT gene is causative in EXT gene mutation negative multiple osteochondromas patients. *Hum Mutat* 2011;32:E2036–49.

36 Kerr DA, Lopez HU, Deshpande V, *et al*. Molecular distinction of chondrosarcoma from chondroblastic osteosarcoma through IDH1/2 mutations. *Am J Surg Pathol* 2013;37:787–95.

37 Pellegrini AE, Drake RD, Qualman SJ. Spindle cell hemangioendothelioma: a neoplasm associated with Maffucci's syndrome. *J Cutan Pathol* 1995;22:173–6.

38 Amary MF, Damato S, Halai D, *et al*. Ollier disease and Maffucci syndrome are caused by somatic mosaic mutations of IDH1 and IDH2. *Nat Genet* 2011;43:1262–5.

39 Pansuriya TC, van Eijk R, d'Adamo P, *et al*. Somatic mosaic IDH1 and IDH2 mutations are associated with Enchondroma and spindle cell hemangioma in Ollier disease and Maffucci syndrome. *Nat Genet* 2011;43:1256–61.

40 Perkins P, Weiss SW. Spindle cell hemangioendothelioma. An analysis of 78 cases with reassessment of its pathogenesis and biologic behavior. *Am J Surg Pathol* 1996;20:1196–204.

41 Weiss SW, Enzinger FM. Spindle cell hemangioendothelioma. A low-grade angiosarcoma resembling a cavernous hemangioma and Kaposi's sarcoma. *Am J Surg Pathol* 1986;10:521–30.

42 Kurek KC, Pansuriya TC, van Ruler MAJH, *et al*. R132C IDH1 mutations are found in spindle cell hemangiomas and not in other vascular tumors or malformations. *Am J Pathol* 2013;182:1494–500.

43 Döhner H, Weisdorf DJ, Bloomfield CD. Acute myeloid leukemia. *N Engl J Med* 2015;373:1136–52.

44 Zhang Y, Wei H, Tang K, *et al*. Mutation analysis of isocitrate dehydrogenase in acute lymphoblastic leukemia. *Genet Test Mol Biomarkers* 2012;16:991–5.

45 Graubert T, Walter MJ. Genetics of myelodysplastic syndromes: new insights. *Hematology Am Soc Hematol Educ Program* 2011;2011:543–9.

46 Pardanani A, Lasho TL, Finke CM, *et al*. IDH1 and IDH2 mutation analysis in chronic- and blast-phase myeloproliferative neoplasms. *Leukemia* 2010;24:1146–51.

47 Medeiros BC, Fathi AT, DiNardo CD, *et al*. Isocitrate dehydrogenase mutations in myeloid malignancies. *Leukemia* 2017;31:272–81.

48 Feng J-H, Guo X-P, Chen Y-Y, *et al*. Prognostic significance of IDH1 mutations in acute myeloid leukemia: a meta-analysis. *Am J Blood Res* 2012;2:254–64.

49 Thol F, Weissinger EM, Krauter J, *et al*. IDH1 mutations in patients with myelodysplastic syndromes are associated with an unfavorable prognosis. *Haematologica* 2010;95:1668–74.

50 Blechacz B, Gores GJ. Cholangiocarcinoma: advances in pathogenesis, diagnosis, and treatment. *Hepatology* 2008;48:308–21.

51 Voss JS, Holtegaard LM, Kerr SE, *et al*. Molecular profiling of cholangiocarcinoma shows potential for targeted therapy treatment decisions. *Hum Pathol* 2013;44:1216–22.

52 Mauzo SH, Lee M, Petros J, *et al*. Immunohistochemical demonstration of isocitrate dehydrogenase 1 (IDH1) mutation in a small subset of prostatic carcinomas. *Appl Immunohistochem Mol Morphol* 2014;22:284–7.

53 Toth LN, de Abreu FB, Tafe LJ. Non-small cell lung cancers with isocitrate dehydrogenase 1 or 2 (IDH1/2) mutations. *Hum Pathol* 2018;78:138–43.

54 Murugan AK, Bojdani E, Xing M. Identification and functional characterization of isocitrate dehydrogenase 1 (IDH1) mutations in thyroid cancer. *Biochem Biophys Res Commun* 2010;393:555–9.

55 Shibata T, Kokubu A. Mutant IDH1 confers an in vivo growth in a melanoma cell line with BRAF mutation. *AJPA* 2020;178:1395–402.

56 Dang L, Su S-SM, Su S. Isocitrate Dehydrogenase Mutation and (R)-2-Hydroxyglutarate: From Basic Discovery to Therapeutics Development. *Annu Rev Biochem* 2017;86:305–31.

57 Boddu P, Borthakur G. Therapeutic targeting of isocitrate dehydrogenase mutant AML. *Expert Opin Investig Drugs* 2017;26:525–30.

58 Fan B, Mellinghoff IK, Wen PY, *et al*. Clinical pharmacokinetics and pharmacodynamics of ivosidenib, an oral, targeted inhibitor of mutant IDH1, in patients with advanced solid tumors. *Invest New Drugs* 2020;38:433–44.

59 Nicolay B, Narayanaswamy R, Amatangelo MD, *et al*. EXTH-34. combined use of the pan IDH mutant inhibitor AG-881 with radiation therapy shows added benefit in an orthotopic IDH1 mutant glioma model in vivo. *Neuro Oncol* 2017;19:vi79.

60 Pusch S, Krausert S, Fischer V, *et al*. Pan-mutant IDH1 inhibitor BAY 1436032 for effective treatment of IDH1 mutant astrocytoma in vivo. *Acta Neuropathol* 2017;133:629–44.

61 Natsume A, Wakabayashi T, Miyakita Y, *et al*. Phase I study of a brain penetrant mutant *IDH1* inhibitor DS-1001b in patients with recurrent or progressive *IDH1* mutant gliomas. *J Clin Oncol* 2019;37:2004.